2026-05-21 08:25

ID

Name :

Surname :

Age : 0yrs. Sex :

H : 0cm W : 0kg

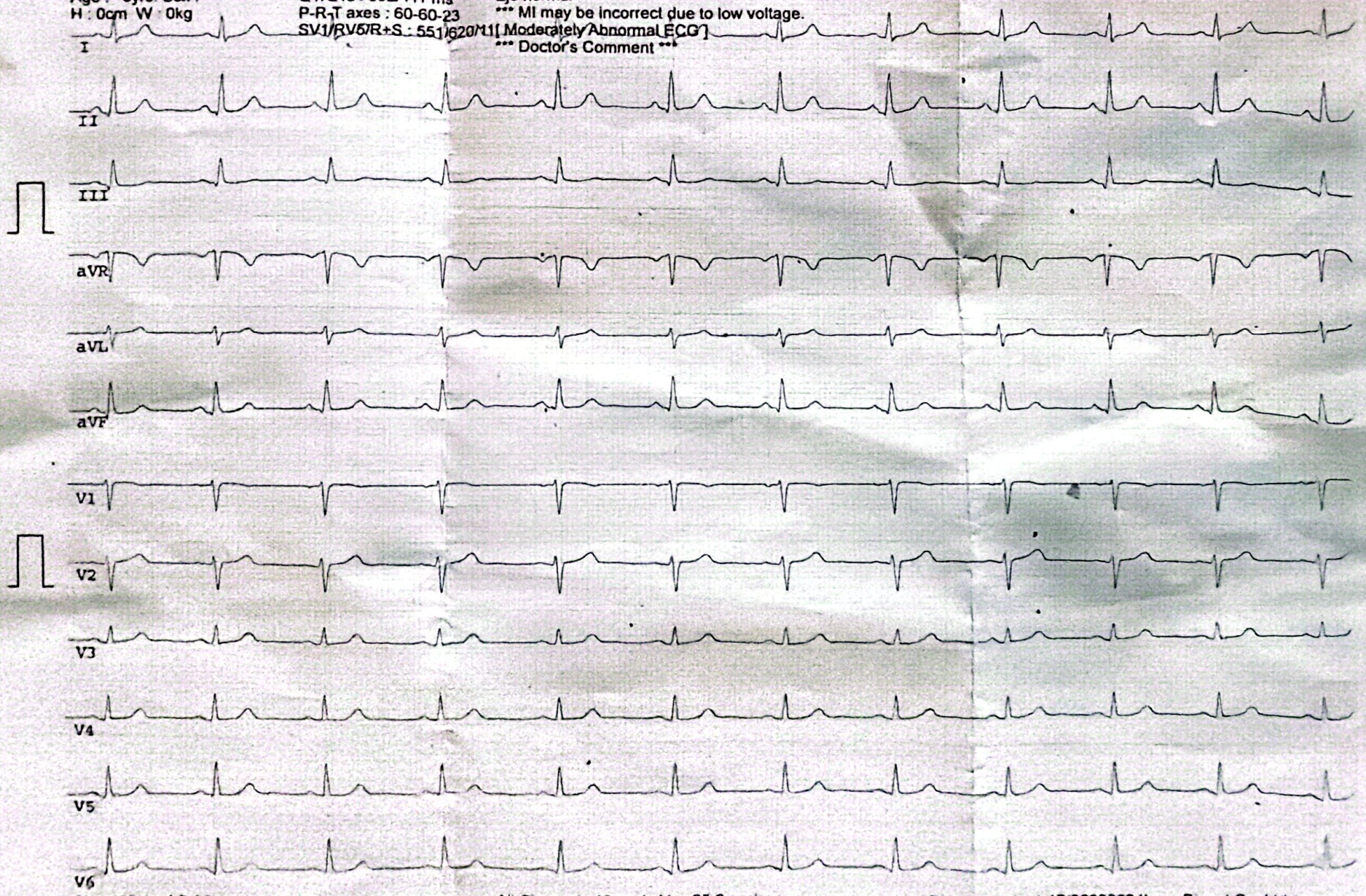
Heart Rate : 70 bpm
PR/RR int. : 136/857 ms
QRS dur. : 78 ms
QT/QTc : 382/411 ms
P-R-T axes : 60-60-23
SV1/RV5/R+S : 551/620/1171

12Channel Rhythm Report

*** Analysis Result *** (Unconfirmed Report)
Ritmo sinusoidal normal
Voltaje bajo (Derivaci®n del Pecho)
Eje normal
*** MI may be incorrect due to low voltage.
[Moderately Abnormal ECG]
*** Doctor's Comment ***

Hospital :

Confirmed by :



0Hz-150Hz, AC 50Hz

All Channels 10mm/mV 25.0mm/sec.

BMS Plus Ver 1.17(20200624) Bionet Co. Ltd

Scanned with CamScanner